



BRANCHIAL FISTULA/ SINUS



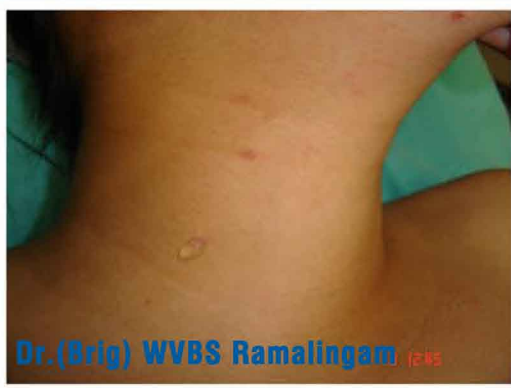

Patient with fistula



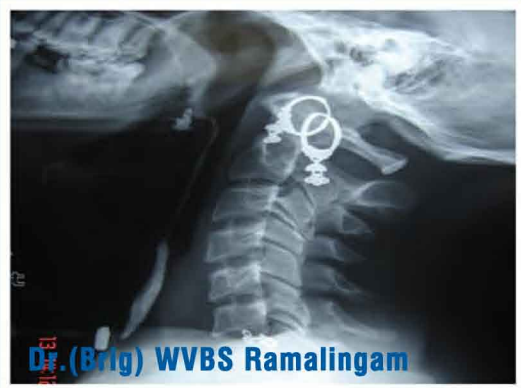

Sinogram AP and Lateral



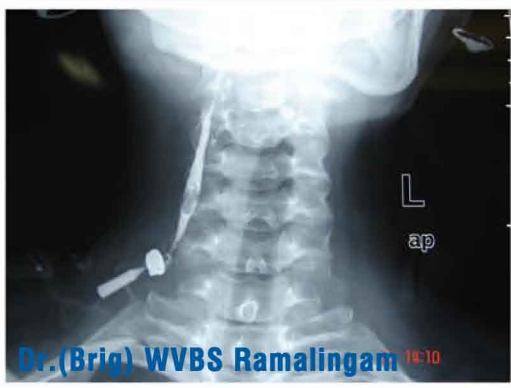

Sinogram AP and Lateral



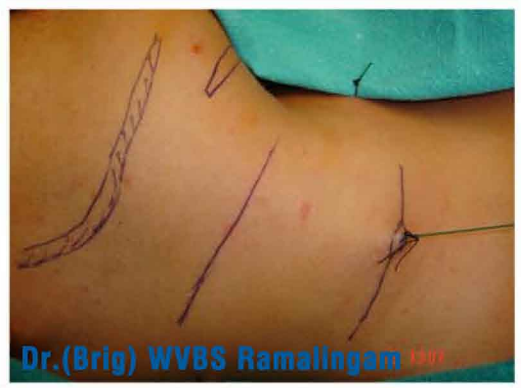

Incision marks



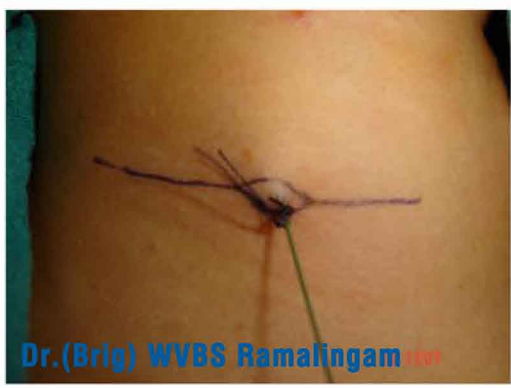

Fistula cannulated with Guide wire



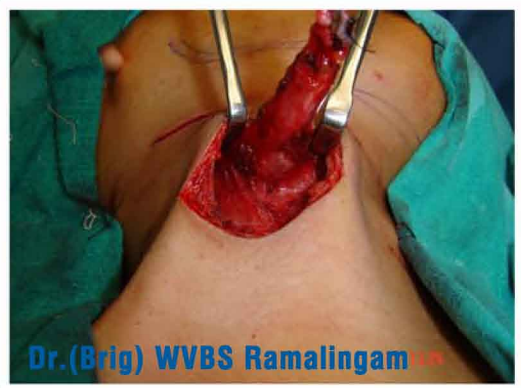

Fistula being dissected out from lower incision



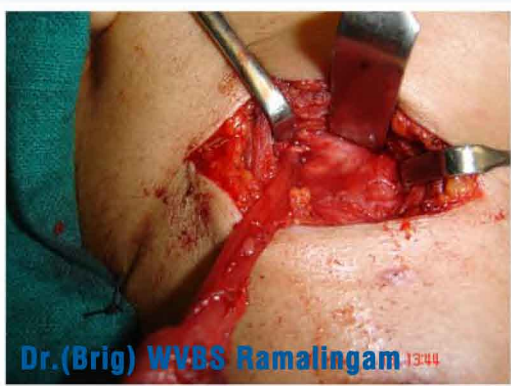

Fistula being dissected out and delivered through upper incision



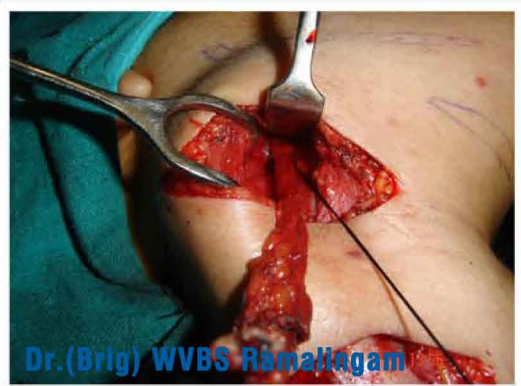

Fistula being dissected out and delivered through upper incision



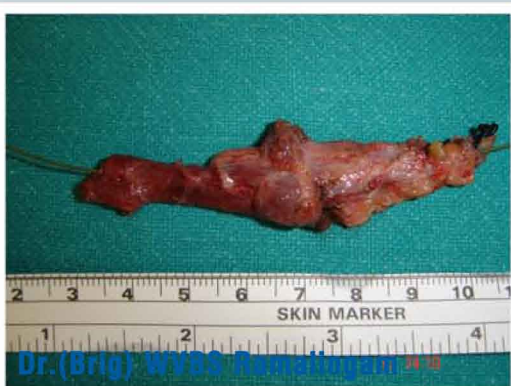

Excised specimen